## CASE REPORT

# Invasive fungal infections: A diagnostic challenge

Akshjot Puri\*<sup>1,2</sup>, Michael Chesser<sup>2,3</sup>, Thomas Lidner<sup>4</sup>

<sup>1</sup>Department of Internal Medicine, Banner University Medical Center, Phoenix, AZ, USA

<sup>2</sup>Department of Internal Medicine, Phoenix VA Medical Center, Phoenix, AZ, USA

<sup>3</sup>Department of Internal Medicine, University of Arizona, College of Medicine, Phoenix, AZ, USA

<sup>4</sup>Department of Pathology, Mayo Clinic Hospital, Phoenix, AZ, USA

| Received: December 31, 2016      | Accepted: April 13, 2017                  | Online Published: April 24, 2017 |
|----------------------------------|---|----------------------------------|
| <b>DOI:</b> 10.5430/crcp.v4n2p15 | URL: https://doi.org/10.5430/crcp.v4n2p15 |                                  |

#### ABSTRACT

**Introduction:** Overall incidence of invasive fungal infections in solid organ transplant recipients is low with the more common infections being invasive candidiasis, aspergillosis and cryptococosis. Zygomycosis comprises of only 0.2%-1.2% of infections in renal transplant recipients with current recommendations advising against routine prophylaxis.

**Case:** The patient was a 60-year-old male with a history of renal transplant 25 years ago on immunosuppressants, chronic transplant glomerulopathy, squamous cell carcinoma post penectomy and bilateral orchiectomy 2 years ago, controlled diabetes and hypertension who presented with pain in the perineal region for 4 days. On exam he was discovered to be afebrile and had a scrotal skin fold with urethral opening from his previous surgery and 2.5 cm induration and tenderness in the left gluteal fold. He was treated with 5 days of Unasyn. A biopsy was taken to rule out recurrence of squamous cell carcinoma and he was discharged home. The patient returned with worsening perineal pain within 3 days. On exam he had progressive induration with erythema, swelling and tenderness in the perineum. An initial white blood cell count of 15.8 increased to 25.8 and blood cultures remained negative. The computed tomography scan showed diffuse edema in the perineum without any evidence of abscesses. Immunosuppression was held and broad spectrum antibiotics were started. His renal failure progressively worsened eventually requiring continuous renal replacement therapy, intensive care transfer and vasopressor support. The biopsy revealed intermingled fibrous tissue with focal necrosis and no evidence of malignant cells. A repeat incision and debridement (I&D) culture showed growth consistent with mucor. He was started on liposomal amphotericin B and taken to the OR for multiple debridements. Unfortunately he progressed to multisystem organ failure and died after transitioning to comfort care.

**Conclusions:** Invasive fungal infections remain one of the life threatening differentials for cellulitis like skin lesions, especially for patients not responding to antibiotics and those who are immunocompromised. Early cultures and histopathology of lesions should be done for diagnosis and to avoid delays in treatment.

Key Words: Invasive fungal infections, Solid organ transplant, Mucor, Immunosuppression

### **1. INTRODUCTION**

The overall incidence of invasive fungal infections (IFI) in solid organ transplant (SOT) recipients is low with the more common infections being invasive candidiasis, aspergillosis and cryptococcosis.<sup>[1-4]</sup> Unlike recipients of liver or lung transplants who are especially vulnerable to invasive candidi-

asis and aspergillosis, the risk of IFI in kidney transplant recipients is low.<sup>[1–4]</sup> Zygomycosis comprises only 0.2%-1.2% of infections in renal transplant recipients.<sup>[1–4]</sup> As per another large sized study mucormycosis occurred in 3 of 8,494 renal transplants between 2001 and 2006 and accounted for 28 of 1,208 cases of IFI among all SOT recipients.<sup>[5]</sup> Currently,

\*Correspondence: Akshjot Puri; Email: akshjot.puri@bannerhealth.com; Address: 1111 East Mcdowell Rd, Phoenix, AZ 85006, USA.

there are no recommendations regarding routine prophylaxis against fungal infections in renal transplant recipients.<sup>[1–4]</sup> The risk factors include T cell depleting drugs, neutropenia, renal failure, poorly controlled diabetes, prior voriconzole or caspofungin use, hematological malignancies, hematopoetic stem cell transplant (HSCT) and iron overload states.<sup>[2]</sup> Incidence is also higher in males.<sup>[2]</sup> Uncontrolled diabetes mellitus is a strong risk factor. One study of SOT and HSCT recipients developing mucormycosis showed the prevalence of diabetes was 43.8%.<sup>[6]</sup>

Here we present a case of a patient with previous history of renal transplant on immunosuppressive therapy who presented with perineal pain and redness with no response to initial antibiotics. Eventually he was found to have mucor infection of skin and soft tissue which led to graft failure, multisystem organ failure and death within 3 weeks of symptom onset.

## 2. CASE PRESENTATION

A 60-year-old male with history of renal transplant 25 years ago on daily cellcept and prednisone with no recent dose adjustments, chronic transplant glomerulopathy, squamous cell carcinoma post penectomy and bilateral orchiectomy 2 years ago, controlled diabetes mellitus (last HbA1c 5.5) and hypertension presented to the hospital with pain in the perineal region for 4 days. He was afebrile and on exam he had altered anatomy consisting of scrotal skin folds with urethral opening from his previous surgery and a new 2.5 cm induration and tenderness in the left gluteal fold without any signs of erythema or swelling. He was treated with 5 days of intravenous Unasyn, a biopsy was taken to rule out recurrence of squamous cell carcinoma and he was discharged home with outpatient follow up. The patient returned within 3 days with worsening perineal pain. On exam this time he had progressive induration with erythema, swelling and tenderness in the perineum. Initial white blood cell count of 15.8 increased to 25.8 with blood cultures showing no growth. The pelvic computed tomography (CT) done without contrast due to baseline glomerulopathy, did not show evidence of any gas, necrosis or abscesses. However, stranding fluid running through the perineum and ischiorectal fossa was seen and was more consistent with skin and soft tissue infection. Comparing the CT from a previous admission, the initial localized edema had tremendously increased, becoming more generalized and dependent (see Figures 1 & 2). His immunosuppression was held and broad spectrum antibiotics were started. His renal failure progressively worsened eventually requiring continuous renal replacement therapy (CRRT), intensive care transfer and vasopressor support. The biopsy done on the previous admission revealed intermingled fibrous tissue with focal fat necrosis but no evidence of malignant cells, angioinvasive necrosis or microbial growth. A repeat incision and debridement (I&D) showed growth consistent with mucor on culture. He was started on liposomal amphotericin B and taken to the OR for multiple debridements. Unfortunately he rapidly progressed to multisystem organ failure and was transitioned to comfort care before subsequently dying. The surgical debridement samples revealed histological evidence of fungal elements (see Figures 3-5).

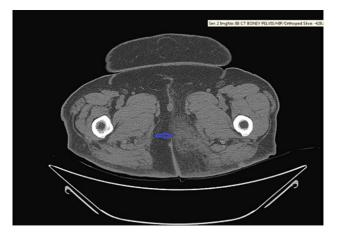

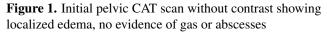

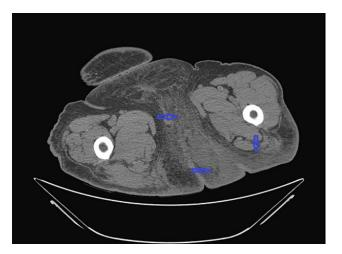

**Figure 2.** Repeat pelvic CAT scan without contrast after 10 days with spreading generalized dependent edema, no evidence of gas or abscesses

## 3. DISCUSSION

IFI are seen in transplant recipients within 3-6 months of transplant but cases after multiple years have also been reported. One review showed 25% of cases occurred after 3 years of transplant.<sup>[7]</sup> The longest follow up was a case after 9 years of transplant.<sup>[8]</sup> In our case the patient developed mucormycosis after 25 years of renal transplant and associated immunosuppressive therapy. As per the TRANSNET study

in SOT recipients, mucor involved the lungs in 56%, sinuses or skin in 13%, and was disseminated in 9% of cases.<sup>[7]</sup> Our patient had multiple risk factors which were contributing to development of an IFI including chronic immunosuppression due to renal transplant, chronic renal failure due to transplant glomerulopathy, diabetes mellitus and male gender.

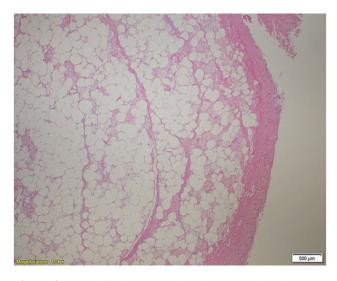

**Figure 3.** Magnification  $40 \times$ , showing necrotic adipose tissue from the surgical debridement sample

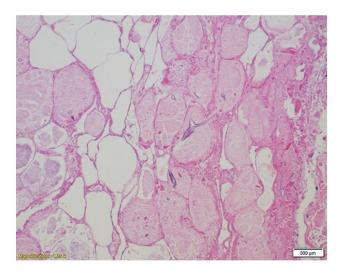

**Figure 4.** Magnification 200×, showing fat with fungal hyphae from surgical debridement sample

Signs like failure to improve with persistent pain despite broad spectrum antibiotics and histological evidence of fibrosis or necrosis point towards fungal infections especially zygomycosis. Mucorales are angioinvasive leading to hemorrhagic necrosis, vascular thrombosis and tissue infarction.<sup>[9,10]</sup> Their hyphae are broad, irregularly branched, thin walled, and sparsely septate and can appear as fibrosis on histopathology.<sup>[9,10]</sup> Another review demonstrated direct exam results were positive in 79% and culture results were positive in 86%.<sup>[11]</sup> Thus sending samples for both studies is very important to avoid missing the diagnosis. In addition, PCR testing should be considered in cases where the histopathology is suggestive of mucorales but cultures are negative.<sup>[10]</sup> Our case highlights the concern of missing the diagnosis on initial biopsy, perhaps due to limited sample size on a core biopsy and eventually confirming it on a larger sized surgical debridement sample.

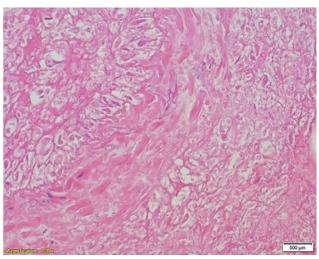

**Figure 5.** Magnification  $400 \times$ , showing necrotic vessel with angioinvasive fungal hyphae from surgical debridement sample

The authors recommend maintaining a broad differential diagnosis when a patient is not improving despite appropriate antibiotics for a presumed cellulitis like lesion. This includes skin and soft tissue necrotizing infections, cutaneous metastases or primary cutaneous malignanies, graft versus host disease in hematopoetic stem cell transplant recipients, IFI especially in patients with risk factors, calciphylaxis, sweet syndrome and rare entities like cutaneous anthrax. Limb and life threatening conditions should be ruled out first. Necrotizing skin and soft tissues infections will often have marked pain out of proportion to cutaneous exam and surgical I&D is the "gold standard" for diagnosis and treatment. The surgical specimens should be examined for fungal elements and should also be sent for concurrent tissue cultures in patients with any risk factors for IFI to facilitate early diagnosis before the infection disseminates or clinical condition deteriorates. Due to the angioinvasive nature of non-aspergillus molds, extensive fibrosis might be seen on histopathology. A core biopsy or localized I&D perhaps can be inadequate and may miss areas with visible fungal elements. Lab parameters like 1-3 beta-d glucan (fungitell) assay and galactomannan antigen being helpful in supporting diagnoses of

some fungal infections are usually not positive in zygomycosis. Hence confirmation of early diagnoses relies heavily on large sized debridement sample and concomitant cultures. Recurrence of his squamous cell cancer or cutaneous involvement from other malignancies, carcinoma erysipeloides which is metastatic cutaneous involvement seen in primary lung, breast, colon and oral cavity squamous cell carcinomas were also on the differential but were not supported by the histopathology. Other diagnostic considerations include the following entities like eosinophilic cellulitis which may have a short prodrome of itching and burning preceding the lesions. The histopathology for this shows dermal infiltration with eosinophils and a peripheral eosinophila.<sup>[12]</sup> Sweet syndrome was also considered and can sometimes appear as cellulitis and usually has well defined erythematous plaques with a mammillated surface with systemic features of arthralgias, myalgias, malaise and fever. Histopathology for this shows dermal infiltration by polymorphonuclear leucocytes.<sup>[13]</sup> Calciphylaxis is seen mostly in patients with ESRD, lesions are painful and erythematous which can subsequently ulcerate.<sup>[14]</sup> Familial Mediterranean fever cases have a positive family history and recurrent episodes. It is associated with fever, serositis and erysipelas like lesions, and is usually a clinical diagnosis.<sup>[15]</sup> Other causes include contact dermatitis which is more pruritic and has suggestive exposure history. This can be often diagnosed on clinical grounds and biopsy shows intraepidermal spongiosis with monocyte and histiocyte dermal infiltration.<sup>[16]</sup> Insect bites and sting lesions are associated with a history of exposure and pruritus and biopsy shows wedge-shaped dermal mixed inflammatory infiltrate with eosinophils.<sup>[16]</sup> Fixed drug reactions have a history of reaction with prior exposure to the

same drug, are usually associated with itching and burning and can involve lips and/or genitalia. Thus, in all cases the diagnosis can be mainly made on clinical grounds or with evidence from histopathology. However, in a patient with risk factors for IFI, a repeat larger size surgical incision and debridement should be pursued if the initial biopsy is not diagnostic.

Overall mortality rate among SOT recipients with mucor is 38%-48%, much higher than other invasive fungal infections.<sup>[1,17–19]</sup> In a population of renal transplant patients with IFI the mortalities were 15% for invasive candidiasis, 45% for aspergillosis, 71% for crytpococcosis and 100% for non-aspergillus molds.<sup>[1]</sup> Delay in the administration of amphotericin based regimens by > 5 days is associated with a 2 fold increase in mortality.<sup>[20]</sup> Thus early diagnosis and treatment initiation is imperative.

## 4. CONCLUSION

The diagnosis of mucormycosis is challenging and is often delayed, as the clinical presentation is not very specific and symptoms and signs are often muted by the blunted immune response in these patients. Considering a broad differential including IFI for inflammatory skin and soft tissue lesions in patients with risk factors especially those who are immunocompromised is very crucial. Early tissue sampling for both cultures and histopathology should be done for diagnosis. In patients with risk factors initial negative biopsy should be quickly followed by larger sized debridement to capture the fungal elements for a timely diagnosis so as to prevent extensive tissue necrosis, fungal dissemination and multisystem organ failure.

#### REFERENCES

- Santos T, Aguiar B, Santos L, et al. Invasive fungal infections after kidney transplantation: A single-center experience. Transplant Proc. 2015; 47(4): 971-5. PMid: 26036497. https://doi.org/10.101 6/j.transproceed.2015.03.040
- Petrikkos G, Skiada A, Lortholary O, et al. Epidemiology and clinical manifestations of mucormycosis. Clinical Infectious Diseases. 2012; 54 (1): S23-34. PMid: 22247442. https://doi.org/10.1093/ cid/cir866
- [3] Chkhotua A, Yussim A, Tovar A, et al. Mucormycosis of the renal allograft: case report and review of the literature. Transpl Int. 2001; 14(6): 438-41. PMid: 11793042. https://doi.org/10.1111/j. 1432-2277.2001.tb00083.x
- [4] Nampoory MR, Khan ZU, Johny KV, et al. Invasive fungal infections in renal transplant recipients. J Infect. 1996; 33(2): 95-101. https://doi.org/10.1016/S0163-4453(96)92986-2
- [5] Park BJPP, Wannemuehler KA, Alexander BP, et al. Invasive non aspergillus mold infections in transplant recipients, United States,

2001-2006. Emerg Infect Dis. 2011; 17: 1855-64. PMid: 22000355. https://doi.org/10.3201/eid1710.110087

- [6] Hamdi T, Karthikeyan V, Alangaden GJ. Mucormycosis in a renal transplant recipient: case report and comprehensive review of literature. International Journal of Nephrology. 2014; 1-8. PMid: 24688793. https://doi.org/10.1155/2014/950643
- [7] Pappas PG, Alexander BD, Andes DR, et al. Invasive fungal infections among organ transplant recipients: results of the Transplant-Associated Infection Surveillance Network (TRANSNET). Clin Infect Dis. 2010; 50: 1101-11. PMid: 20218876. https://doi.org/ 10.1086/651262
- [8] Godara SM, Kute VB, Goplani KR, et al. Mucormycosis in renal transplant recipients: predictors and outcome. Saudi J Kidney Dis Transpl. 2011; 22(4): 751-6. PMid: 21743222.
- [9] Fungal infections. American Journal of Transplantation. 2004; Suppl, vol. 4, supplement 10: 110-134. https://doi.org/10.1111/j. 1600-6135.2004.00735.x

- [10] Green JP, Karras DJ. Update on emerging infections: news from the centers for disease control and prevention. Annals of Emergency Medicine. 2012; 59: 53-54. PMid: 22177678.
- [11] Xhaard AL, Porcher R, Dannaoui E, et al. Mucormycosis after allogenic hematopoietic stem cell transplantation: a French Multicenter cohort study (2003-2008). Clin Microbiol Infect; revised.
- [12] Aberer W, Konrad K, Wolff K. Wells' syndrome is a distinctive disease entity and not a histologic diagnosis. J Am Acad Dermatol. 1988; 18: 105-114. https://doi.org/10.1016/S0190-962 2(88)70016-X
- [13] Callen JP. Neutrophilic dermatoses. Dermatol Clin. 2002; 20: 409-419. https://doi.org/10.1016/S0733-8635(02)00006-2
- [14] Fine A, Zacharias J. Calciphylaxis is usually non-ulcerating: risk factors, outcome and therapy. Kidney Int. 2002; 61: 2210-2217. PMid: 12028462. https://doi.org/10.1046/j.1523-1755.2002.0 0375.x
- [15] Falagas ME, Vergidis PI. Narrative review: diseases that masquerade as infectious cellulitis. Ann Intern Med. 2005; 142: 47-55. https: //doi.org/10.7326/0003-4819-142-1-200501040-00011

- [16] Fitzpatrick TB, Johnson RA, Wolff K. Color atlas & synopsis of clinical dermatology: common and serious diseases. 4th ed. New York, NY: The McGraw-Hill Companies; 2001.
- [17] Roden MM, Zaoutis TE, Buchanan WL, et al. Epidemiology and outcome of zygomycosis: a review of 929 reported cases. Clin Infect Dis. 2005; 41: 634-53. PMid: 16080086. https://doi.org/10.1 086/432579
- [18] Almyroudis NG, Sutton DA, Linden P, et al. Zygomycosis in solid organ transplant recipients in a tertiary transplant center and review of the literature. Am J Transplant. 2006; 6: 2365-74. PMid: 16925570. https://doi.org/10.1111/j.1600-6143.2006.01496.x
- [19] Chakrabarti A, Chatterjee SS, Das A, et al. Invasive zygomycosis in India: experience in a tertiary care hospital. Postgrad Med J. 2009; 85: 573-81. PMid: 19892892. https://doi.org/10.1136/pgmj .2008.076463
- [20] Chamilos G, Lewis RE, Kontoyiannis DP. Delaying amphotericin B based frontline therapy significantly increases mortality among patients with hematological malignancy who have zygomycosis. Clin Infect Dis. 2008; 47: 503-9. PMid: 18611163. https://doi.org/ 10.1086/590004