# **CASE REPORTS**

# Thrombotic thrombocytopenic purpura associated with *Klebsiella* pneumonia in the background of alcoholic liver cirrhosis

Satoshi Ichikawa\*<sup>1,2</sup>, Keiju Sasaki<sup>1</sup>, Taro Takahashi<sup>2</sup>, Masaki Hayakawa<sup>3</sup>, Masanori Matsumoto<sup>3</sup>, Hideo Harigae<sup>1</sup>

<sup>1</sup>Department of Hematology and Rheumatology, Tohoku University Graduate School of Medicine, Sendai, Japan

<sup>2</sup>Department of Hematology, Osaki Citizen Hospital, Osaki, Japan

<sup>3</sup>Department of Blood Transfusion Medicine, Nara Medical University, Kashihara, Japan

Received: April 23, 2016	Accepted: May 25, 2016	Online Published: June 15, 2016	
<b>DOI:</b> 10.5430/crim.v3n3p30	URL: http://dx.doi.org/10.5430/crim.v3n3p30		

#### ABSTRACT

A 75-year-old male patient with alcoholic liver cirrhosis was emergently admitted due to systemic convulsion and *Klebsiella* pneumonia. He was referred to us due to severe thrombocytopenia  $(7,000/\mu l)$ , and we suspected thrombotic thrombocytopenic purpura (TTP) considering the coexistence of hemolytic findings and neurological symptoms. We promptly performed plasma exchange and administration of corticosteroids, resulting in full recovery of symptoms and laboratory findings in a week. The diagnosis of TTP was confirmed by severely decreased ADAMTS13 activity (less than 0.5%) and detection of ADAMTS13 inhibitor. In this case, we speculated that TTP was triggered by *Klebsiella* pneumonia in the background of advanced alcoholic liver cirrhosis. This is the first report describing the complication of *Klebsiella* pneumonia and TTP. It is important to be aware that patients complicated with severe liver disease could be vulnerable to TTP.

Key Words: Thrombotic thrombocytopenic purpura, ADAMTS13, Alcoholic liver cirrhosis, Klebsiella pneumonia

### **1. INTRODUCTION**

Thrombotic thrombocytopenic purpura (TTP) is a lifethreatening disease characterized by microangiopathic hemolytic anemia, thrombocytopenia, and various organ dysfunctions. TTP is caused by dysfunction of a disintegrin-like metalloproteinase with thrombospondin type 1 motifs 13 (ADAMTS13), a metalloprotease that cleaves von Willebrand factor (VWF). Lack of ADAMTS13 activity leads to excessive formation of very large multimers of VWF and subsequent microthrombi in small vessels, thus resulting in microcirculatory disturbances bringing about renal insufficiency and psychosomatic symptoms.<sup>[1,2]</sup> TTP consists of an acquired disease, which occurs frequently in elderly men in Japan,<sup>[3]</sup> and a rare congenital disease known as Upshaw–Schulman syndrome.<sup>[4]</sup> Inactivation of ADAMTS13 in acquired TTP is caused by an autoantibody to ADAMTS13, known as ADAMTS13 inhibitor. It has recently been reported, however, that ADAMTS13 activity can decline in various conditions, such as liver cirrhosis and systemic inflammation.<sup>[5,6]</sup> In some cases, TTP could be caused by complicated mechanisms.

Here, we report a case of TTP that occurred in the background of alcoholic liver cirrhosis and was possibly triggered by *Klebsiella* pneumonia. This case highlights the complex pathophysiology of TTP in a patient with severe liver disease.

<sup>\*</sup>Correspondence: Satoshi Ichikawa, MD, PhD; Email: satoshi.ichikawa.b4@tohoku.ac.jp; Address: Department of Hematology and Rheumatology, Tohoku University Hospital, 1-1 Seiryo-cho, Sendai 980-8574, Japan.

Complete Blo	od Test	0 1	Serum Biochemistry			Immunology			
WBC	6,890	/µl	T-bil	3.49	mg/dl	Haptoglobin	< 10	mg/dl	
Neut	80.7	%	D-bil	1.62	mg/dl	IgG	1,827	mg/dl	
Lymp	11.2	%	AST	44	IU/L	IgA	1,278	mg/dl	
Mono	7.8	%	ALT	12	IU/L	IgM	138	mg/dl	
Eosi	0.3	%	ALP	839	IU/L	Direct Coombs test (1+; nonspecific)			
Hb	7.9	g/dl	LDH	559	IU/L	Indirect Coombs test (-)			
Ht	22.2	%	γ-GTP	212	IU/L	Antinuclear antibody (–)			
MCV	91.4	fl	ChE	65	IU/L	PR3-ANCA (-)			
Ret	63	‰	BUN	24.7	mg/dl	MPO-ANCA (-)			
PLT	7,000	/µl	Cr	0.75	mg/dl	ADAMTS13 activity < 0.5%			
Coagulation			UA	3.3	mg/dl	ADAMTS13 inhibitor 0.6 Bethesda units/ml			
PT-INR	1.28		Na	127	mEq/L				
APTT	35.1	sec	Cl	94	mEq/L				
Fib	231	mg/dl	Κ	3.9	mEq/L				
FDP	15.2	µg/ml	Ca	8.4	mg/dl				
D-dimer	8.4	µg/ml	IP	2.1	mg/dl				
Urinalysis			NH <sub>3</sub>	58	µg/dl				
S.G.	1.025		ТР	7.2	g/dl				
pН	6		ALB	2.3	g/dl				
Protein	(±)		CRP	5.14	mg/dl				
Glucose	(4+)		Glu	639	mg/dl				
Urobilinogen	(2+)		HbA <sub>1c</sub>	9.9	%				
O.B.	(2+)								
Ketone	(-)								

Table 1. Laboratory findings at presentation

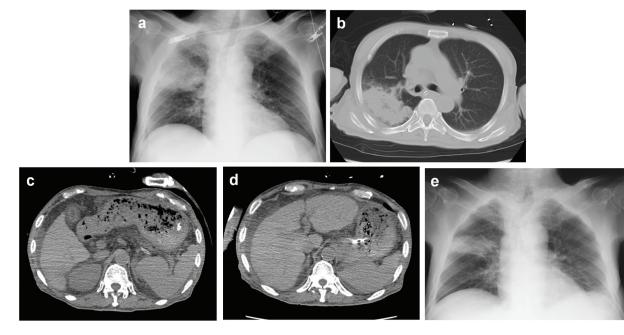

**Figure 1.** Radiological findings on admission. (a, b) Pneumonia in the right upper lobe was detected by X-ray and Computed tomography (CT); (c, d) CT of the abdomen showed atrophic liver and ascites, consistent with liver cirrhosis. Splenomegaly was not conspicuous; (e) A week after initiation of antibiotic therapy, pneumonia was well controlled

#### 2. CASE REPORT

A 75-year-old male patient was admitted to the emergency department of our hospital due to systemic convulsion, which was well controlled by anticonvulsants, and prolonged disturbance of consciousness. He had previously been diagnosed with diabetes mellitus and severe alcoholic liver cirrhosis, which had not been controlled well because of alcohol abuse. On admission, he was mildly febrile (body temperature, 37.8°C) with stable vital signs and respiratory state. He was in a delirium state with disorientation; otherwise no apparent neurological deficits were detected on examination. Laboratory findings at presentation are shown in Table 1. Complete blood test revealed severe thrombocytopenia and moderate anemia with increased reticulocytes. White blood cell count was normal. Peripheral blood smear presented sporadic red cell fragmentation. Coagulatory function was

mildly disturbed. Serum biochemistry indicated elevation of lactic dehydrogenase and indirect bilirubin. Transaminase level was slightly elevated. Cholinesterase and albumin were markedly reduced. There was no renal dysfunction. The C-reactive protein level was moderately elevated. Ammonia level was not elevated. There was marked hyperglycemia without ketonuria. X-ray and computed tomography (CT) revealed pulmonary consolidation in the upper right lung, suggesting acute pneumonia (see Figure 1a, b). CT also revealed atrophic changes of the liver with ascites suggesting severe liver cirrhosis (see Figure 1c, d), which was scored as C according to the Child-Pugh classification. His usual medications were branched chain amino acid, ursodeoxycholic acid (for liver cirrhosis), telmisartan, amlodipine (for hypertension), lansoprazole (for gastroesophageal reflux disease), zonisamide, levetriacetam (for seizure) and insulin; they had been prescribed for several months.

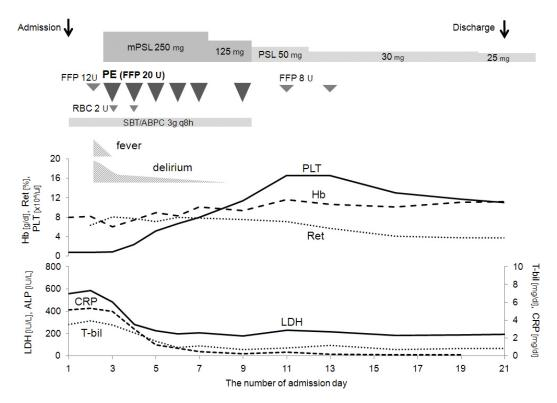

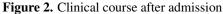

ALP: alkaline phosphatase; CRP: C-reactive protein; FFP: fresh frozen plasma; Hb: hemoglobin; LDH: lactic dehydrogenase; mPSL: methylprednisolone; PE: plasma exchange; PLT: platelet; PSL: prednisolone; RBC: red blood cell; Ret: Reticulocyte; SBT/ABPC: sulbactam/ampicillin; T-bil: total bilirubin.

Due to severe thrombocytopenia, the patient was referred to us the day after admission, and we suspected TTP considering the findings of hemolytic anemia with schistocytes and marked thrombocytopenia. His clinical course is shown in Figure 2. We immediately administered fresh frozen plasma (FFP) and subsequently performed plasma exchange (PE) every day from the 3<sup>rd</sup> admission day. We also administered methylprednisolone (125 mg twice daily) to suppress possible ADAMTS13 inhibitor. His consciousness level was rapidly ameliorated. Findings of hemolysis also improved immediately, and platelet level increased gradually within a few days. On the 11<sup>th</sup> admission day, platelet count was

normalized, and PE was then stopped. Sputum culture at the time of admission yielded *Klebsiella* pneumoniae with favorable sensitivity for most antibiotics, and the pneumonia was well controlled by antibiotics (sulbactum/ampicillin, 3 g q8h) (see Figure 1e). ADAMTS13 activity was undetectable at the time of admission, and a diagnosis of TTP was established. ADAMTS13 inhibitor level was slightly elevated (0.6 Bethesda units/ml). None of his usual medications described above have been reported to be associated with TTP. After discontinuation of PE, steroid was tapered without recurrence of TTP. His general condition also recovered well, and he was discharged on the 21st admission day. ADAMTS13 ac-

tivity recovered favorably, and thereafter steroid was further tapered without recurrence of disease. ADAMTS13 activity has been potentiated at a relatively low level for 3 months. After remission, ADAMTS13 inhibitor was transiently detected (0.6 Bethesda units/ml), but disappeared thereafter (see Figure 3). VWF multimer analysis of plasma (see Figure 4) revealed existence of substantial amount of unusually large VWF multimers (UL-VWFM) in remission phase as well as in acute phase of TTP. The total amount of VWF antigen was also increased in remission state of TTP, which is considered to be caused by alcoholic liver cirrhosis.

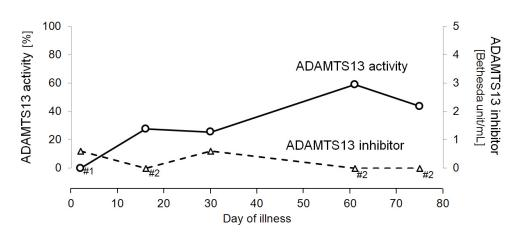

**Figure 3.** Changes in ADAMTS13 activity and inhibitor titer #1 ADAMTS13 activity was below 0.5%; #2 ADAMTS13 inhibitor titer was below 0.5 Bethesda units/ml.

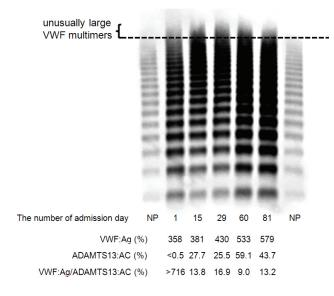

Figure 4. VWF multimer analysis

AC: activity; Ag: antigen; NP: normal plasma.

#### **3. DISCUSSION**

TTP is caused by inhibition of metalloprotease ADAMTS13 activity by autoantibody (called ADAMTS13 inhibitor), resulting in accumulation of ultra-large VWF multimers and platelet thrombi formation in the systemic microcirculation.<sup>[7]</sup> It was reported that the inhibitor titer is varied in each case, and it remains controversial whether the inhibitor level can be used to predict treatment efficacy or clinical prognosis.<sup>[8,9]</sup> However, Kremer Hovinga et al. recently reported that a low inhibitor titer of (less than 2 BU/ml) was associated with higher survival rate among patients with low ADAMTS13 activity (< 10%), in a population-based study of TTP.<sup>[10]</sup> Consistent with this report, in the present case, ADAMTS13 activity at diagnosis was extremely low (< 0.5%) with low inhibitor level (0.6 Bethesda units/ml), and short-term and relatively few plasma exchanges were sufficient for remission of TTP.

Decreased ADAMTS13 activity has also been documented in various conditions, such as liver disease and systemic inflammation. Uemura *et al.* analyzed ADAMTS13 activity and its related parameters in plasma from 33 patients with chronic hepatitis and 109 patients with liver cirrhosis (LC), and reported that ADAMTS13 activity decreased with increasing severity of liver disease.<sup>[5]</sup> They also showed severe deficiency (< 3% of controls) in five cases of endstage LC, one of whom experienced clinical TTP, and detection of plasma ADAMTS13 inhibitor in 83% of patients with severe to moderate ADAMTS13 activity deficiency. As ADAMTS13 is produced by hepatic stellate cells,<sup>[11]</sup> it is reasonable that ADAMTS13 activity is diminished in proportion to the degree of liver damage resulting in a decrease of hepatic stellate cells. Moreover, Ishikawa et al. reported decreased ADAMTS13 activity and increased VWF in patients with alcoholic hepatitis, which could be induced not only by proinflammatory cytokinemia but also by ADAMTS13 inhibitor.<sup>[12]</sup> Furthermore, Reuken et al. recently reported that systemic inflammation complicating advanced cirrhosis is accompanied by reduced activity of ADAMTS13, promoting a prothrombotic function of VWF.<sup>[6]</sup> In this case, it was assumed that TTP was triggered by the inflammatory state due to Klebsiella pneumonia in the background of advanced alcoholic liver cirrhosis. It is somewhat questionable, however, whether ADAMTS13 activity was substantially elevated after remission of TTP; this might be explained by improvement of his lifestyle and total abstinence from alcohol.

To our knowledge, this is the first case report of TTP associated with *Klebsiella* pneumonia. With regard to the relationships among TTP, ADAMTS13, and infectious diseases, it has been reported that ADAMTS13 activity is decreased in sepsis patients.<sup>[13–15]</sup> This could be at least partially explained by significant inhibition of ADAMTS13 activity by the inflammatory cytokine interleukin-6, resulting in a diminished rate of cleavage of ultra-large VWF multimers.<sup>[16]</sup> Peigne *et al.* recently reported that septic shock could be associated with partial functional deficiency of ADAMTS13, the mechanism of which may be related to IL-6-mediated inhibition, based on a prospective cohort study of 72 patients with septic shock.<sup>[17]</sup> They also reported that ADAMTS13 functional deficiency can be a prognostic factor for mortality in septic shock patients. Other than sepsis, cases of TTP associated with infection have been reported sporadically with various pathogens, such as influenza virus,<sup>[18–20]</sup> Brucella,<sup>[21]</sup> Mycoplasma,<sup>[22, 23]</sup> *etc.* In these cases, TTP could be caused by ADAMTS13 inhibitor production triggered by infection, as well as decreased ADAMTS13 activity by inflammatory cytokines, including interleukin-6.

In addition, it was revealed that UL-VWFM existed even in a remission state of TTP in the present case. This suggests that the patient has a thrombotic tendency in a natural state, which is probably influenced by alcoholic liver cirrhosis. Therefore, it is possible that this patient is potentially at risk of outbreak of TTP, and special caution should be paid to the recurrence of TTP.

In summary, we reported a case of TTP that was possibly triggered by *Klebsiella* pneumonia in the background of advanced alcoholic liver cirrhosis. It is important to be aware that patients complicated with severe liver disease could be vulnerable to TTP, as prompt and appropriate diagnosis of TTP could be difficult due to the complex clinical conditions in such patients and delay of treatment initiation could be fatal.

#### **ACKNOWLEDGEMENTS**

M. Matsumoto received honoraria from the Asahi Kasei Pharma Corporation.

# **CONFLICTS OF INTEREST DISCLOSURE**

The authors have declared no conflicts of interest.

# REFERENCES

- [1] George JN. How I treat patients with thrombotic thrombocytopenic purpura: 2010. Blood. 2010; 116(20): 4060-9. PMid:20686117 http://dx.doi.org/10.1182/blood-2010-07-271445
- Sadler JE. Von Willebrand factor, ADAMTS13, and thrombotic thrombocytopenic purpura. Blood. 2008; 112(1): 11-8. PMid:18574040 http://dx.doi.org/10.1182/blood-2008-0 2-078170
- [3] Matsumoto M, Bennett CL, Isonishi A, et al. Acquired idiopathic ADAMTS13 activity deficient thrombotic thrombocytopenic purpura in a population from Japan. PloS One. 2012; 7(3): e33029. Epub 2012/03/20. PMid:22427934 http://dx.doi.org/10.1371/jou rnal.pone.0033029
- [4] Fujimura Y, Matsumoto M, Isonishi A, et al. Natural history of Upshaw-Schulman syndrome based on ADAMTS13 gene analysis in Japan. Journal of Thrombosis and Haemostasis. 2011; 9 Suppl 1: 283-301. PMid:21781265

- [5] Uemura M, Fujimura Y, Matsumoto M, et al. Comprehensive analysis of ADAMTS13 in patients with liver cirrhosis. Thrombosis and Haemostasis. 2008; 99(6): 1019-29. http://dx.doi.org/10.11 60/th08-01-0006
- [6] Reuken PA, Kussmann A, Kiehntopf M, et al. Imbalance of von Willebrand factor and its cleaving protease ADAMTS13 during systemic inflammation superimposed on advanced cirrhosis. Liver International. 2015; 35(1): 37-45. PMid:25113276 http://dx.doi.org /10.1111/liv.12657
- [7] Kremer Hovinga JA, Lammle B. Role of ADAMTS13 in the pathogenesis, diagnosis, and treatment of thrombotic thrombocytopenic purpura. Hematology Am Soc Hematol Educ Program. 2012; 2012: 610-6.
- [8] Coppo P, Wolf M, Veyradier A, et al. Prognostic value of inhibitory anti-ADAMTS13 antibodies in adult-acquired thrombotic thrombocytopenic purpura. British Journal of Haematology. 2006; 132(1): 66-74. PMid:16371021 http://dx.doi.org/10.1111/j .1365-2141.2005.05837.x

- [9] Bohm M, Betz C, Miesbach W, et al. The course of ADAMTS-13 activity and inhibitor titre in the treatment of thrombotic thrombocytopenic purpura with plasma exchange and vincristine. British Journal of Haematology. 2005; 129(5): 644-52. PMid:15916687 http://dx.doi.org/10.1111/j.1365-2141.2005.05512.x
- [10] Kremer Hovinga JA, Vesely SK, Terrell DR, et al. Survival and relapse in patients with thrombotic thrombocytopenic purpura. Blood. 2010; 115(8): 1500-11. PMid:20032506 http://dx.doi.org/10. 1182/blood-2009-09-243790
- [11] Zhou W, Inada M, Lee TP, et al. ADAMTS13 is expressed in hepatic stellate cells. Laboratory Investigation. 2005; 85(6): 780-8. PMid:15806136 http://dx.doi.org/10.1038/labinvest .3700275
- [12] Ishikawa M, Uemura M, Matsuyama T, et al. Potential role of enhanced cytokinemia and plasma inhibitor on the decreased activity of plasma ADAMTS13 in patients with alcoholic hepatitis: relationship to endotoxemia. Alcoholism, Clinical and Experimental Research. 2010; 34 Suppl 1: S25-33. Epub 2008/12/20. PMid:19094193 http://dx.doi.org/10.1111/j.1530-0277.2008.00850.x
- [13] Ono T, Mimuro J, Madoiwa S, *et al.* Severe secondary deficiency of von Willebrand factor-cleaving protease (ADAMTS13) in patients with sepsis-induced disseminated intravascular coagulation: its correlation with development of renal failure. Blood. 2006; 107(2): 528-34. PMid:16189276 http://dx.doi.org/10.1182/blood-2005-0 3-1087
- [14] Bockmeyer CL, Claus RA, Budde U, et al. Inflammation-associated ADAMTS13 deficiency promotes formation of ultra-large von Willebrand factor. Haematologica. 2008; 93(1): 137-40. PMid:18166799 http://dx.doi.org/10.3324/haematol.11677
- [15] Kremer Hovinga JA, Zeerleder S, Kessler P, et al. ADAMTS-13, von Willebrand factor and related parameters in severe sepsis and septic shock. Journal of Thrombosis and Haemostasis. 2007; 5(11): 2284-90. PMid:17764538 http://dx.doi.org/10.1111/j.153 8-7836.2007.02743.x
- [16] Bernardo A, Ball C, Nolasco L, *et al.* Effects of inflammatory cytokines on the release and cleavage of the endothelial cell-derived

ultralarge von Willebrand factor multimers under flow. Blood. 2004; 104(1): 100-6. PMid:15026315 http://dx.doi.org/10.1182/b lood-2004-01-0107

- [17] Peigne V, Azoulay E, Coquet I, et al. The prognostic value of ADAMTS13 (a disintegrin and metalloprotease with thrombospondin type 1 repeats, member 13) deficiency in septic shock patients involves interleukin-6 and is not dependent on disseminated intravascular coagulation. Crit Care. 2013; 17(6): R273. PMid:24238574 http://dx.doi.org/10.1186/cc13115
- [18] Jonsson MK, Hammenfors D, Oppegaard O, et al. A 35-year-old woman with influenza A-associated thrombotic thrombocytopenic purpura. Blood Coagulation & Fibrinolysis. 2015; 26(4): 469-72. PMid:25688460 http://dx.doi.org/10.1097/MBC.00000 0000000255
- [19] Koh YR, Hwang SH, Chang CL, et al. Thrombotic thrombocytopenic purpura triggered by influenza A virus subtype H1N1 infection. Transfusion and Apheresis Science. 2012; 46(1): 25-8. http://dx.doi.org/10.1016/j.transci.2011.10.024
- [20] Kosugi N, Tsurutani Y, Isonishi A, et al. Influenza A infection triggers thrombotic thrombocytopenic purpura by producing the anti-ADAMTS13 IgG inhibitor. Intern Med. 2010; 49(7): 689-93. PMid:20371960 http://dx.doi.org/10.2169/internalm edicine.49.2957
- [21] Kiki I, Gundogdu M, Albayrak B, et al. Thrombotic thrombocytopenic purpura associated with Brucella infection. The American Journal of the Medical Sciences. 2008; 335(3): 230-2. PMid:18344698 http://dx.doi.org/10.1097/MAJ.0b013 e3180d09f19
- [22] Bar Meir E, Amital H, Levy Y, et al. Mycoplasma-pneumoniaeinduced thrombotic thrombocytopenic purpura. Acta Haematologica. 2000; 103(2): 112-5. PMid:10838456 http://dx.doi.org/10. 1159/000041030
- [23] Cameron D, Welsby P, Turner M. Thrombotic thrombocytopenic purpura due to Mycoplasma pneumoniae. Postgraduate Medical Journal. 1992; 68(799): 393-4. PMid:1630998 http://dx.doi.org/10.11 36/pgmj.68.799.393